CASE 6

- Girl, 11 years old.
- Left lower limb, chronic pain

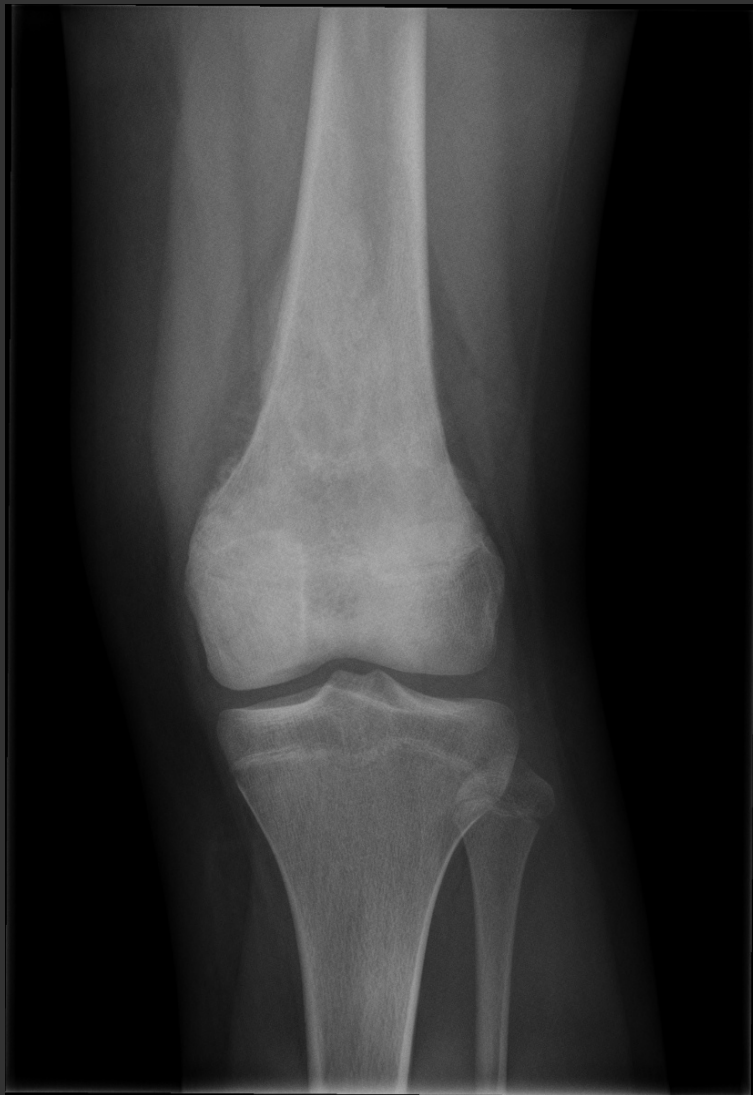

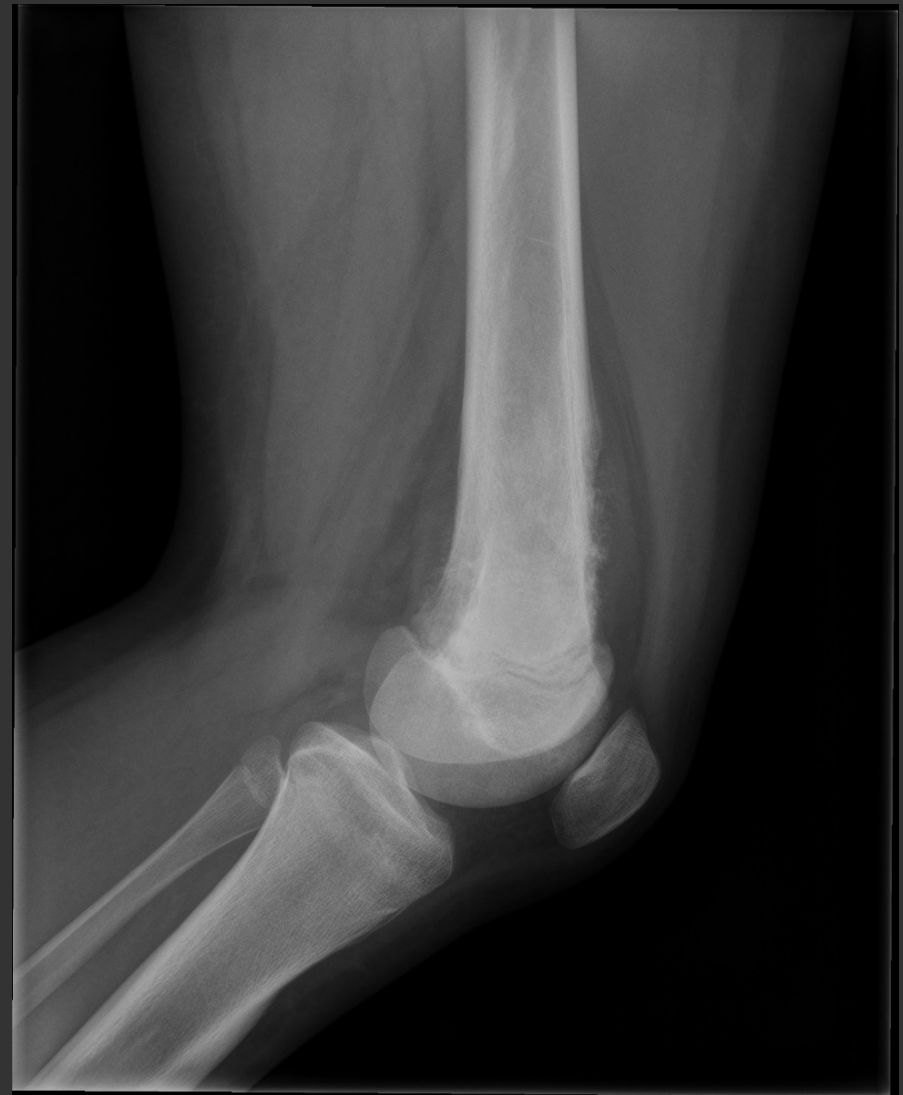

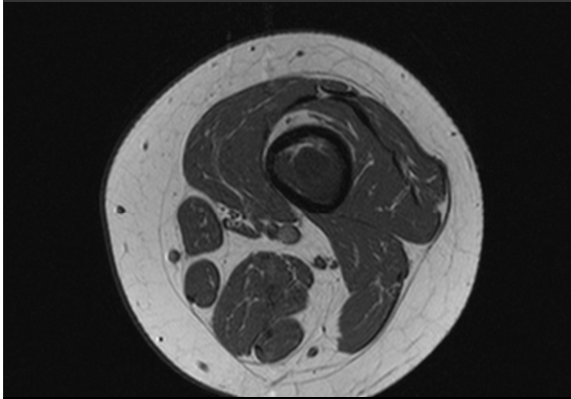

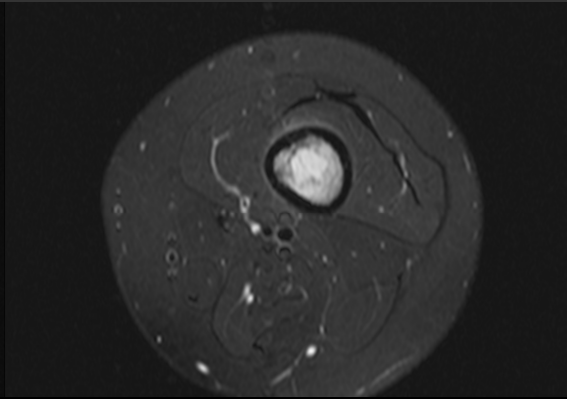

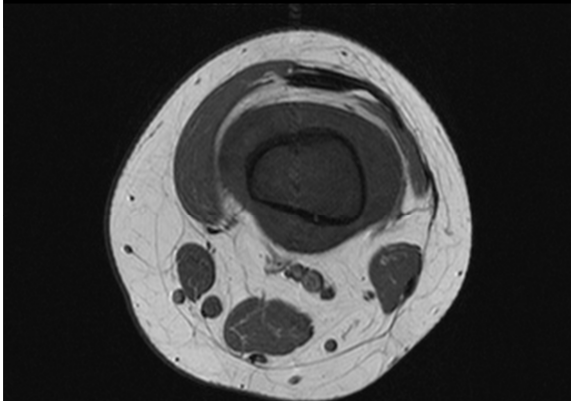

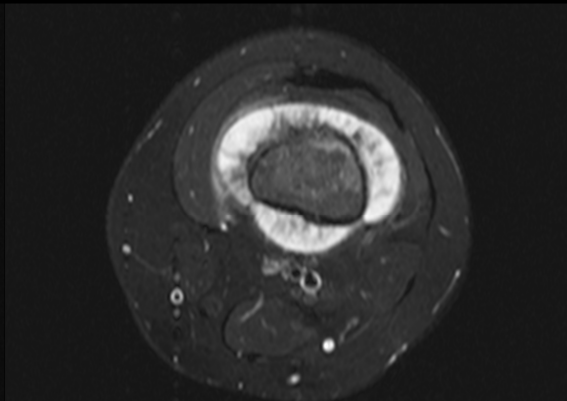

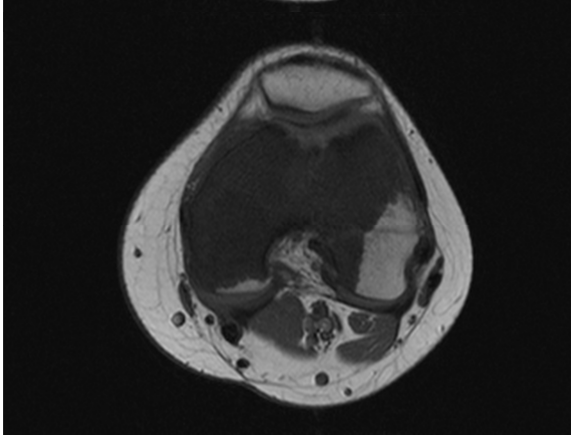

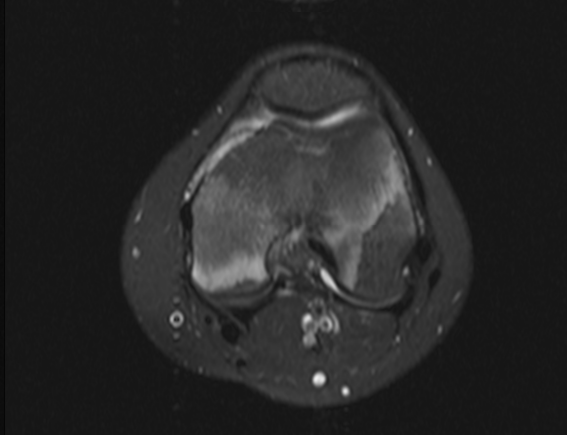

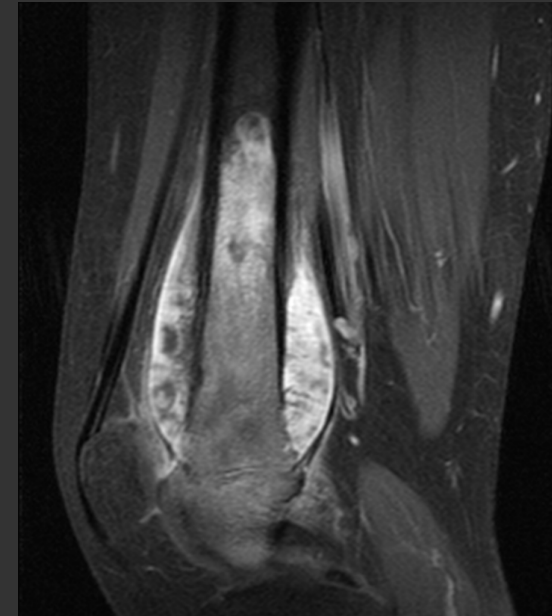

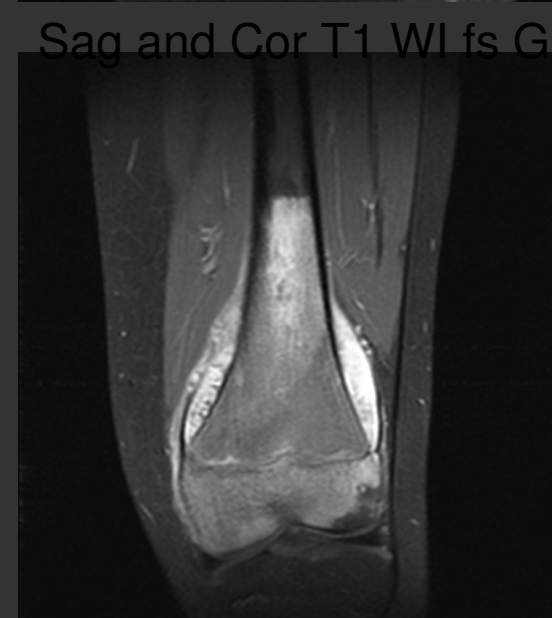

Sag and Cor T1 WI fs Gad

Axial T1 WI

Axial T2FS WI



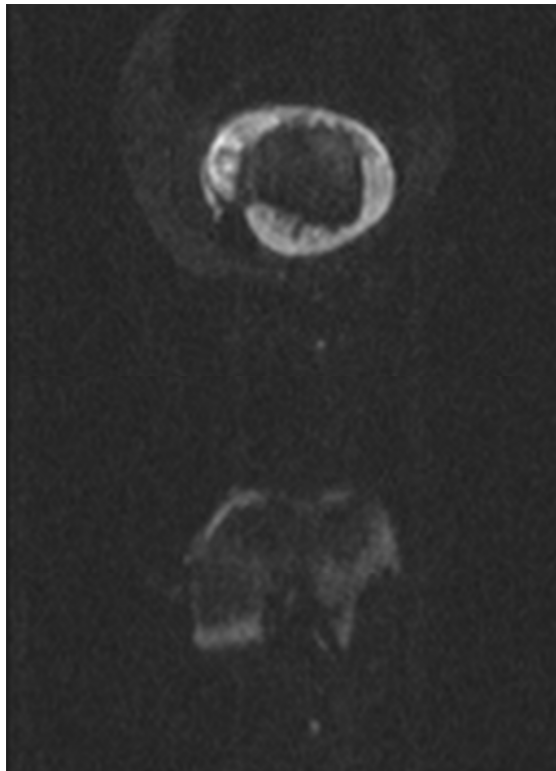

Axial DWI



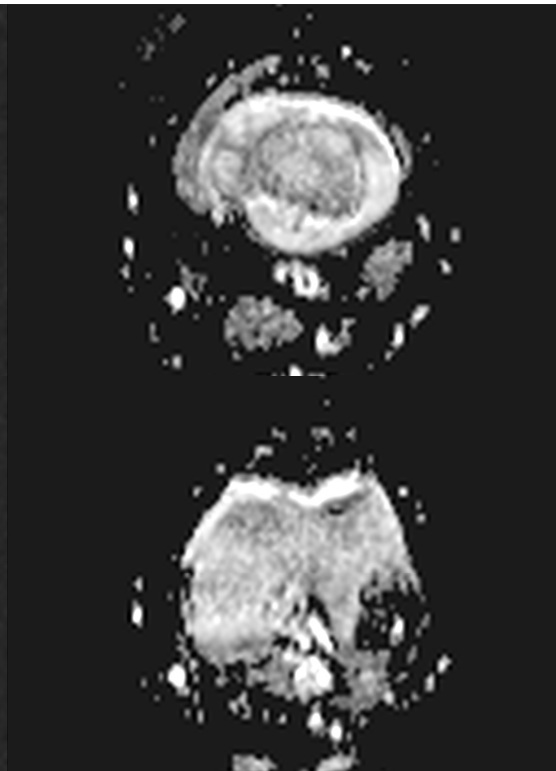

Axial ADC



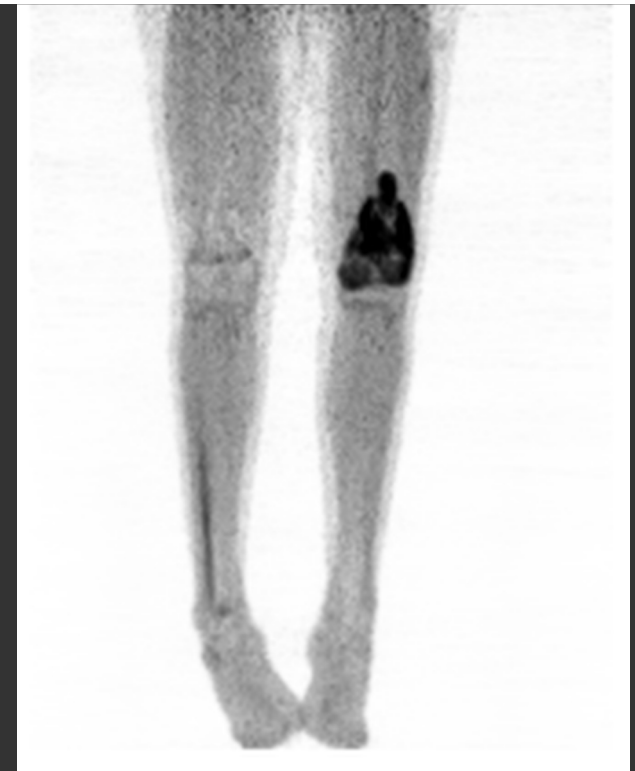

Cor and Ax PET-CT



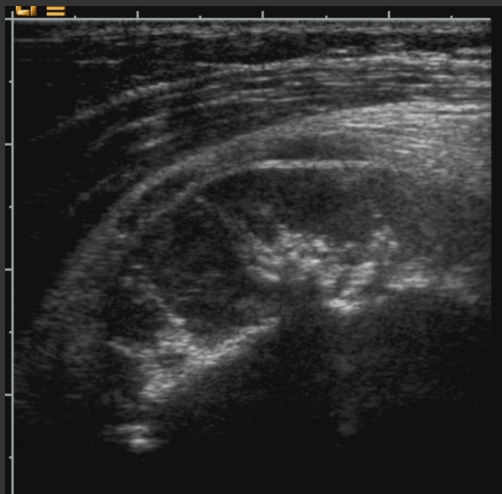

US

