Case 5

- Male, 17 years old.
- Palpable soft tissue mass with bluish skin lesion on the dorsum of the foot.

US



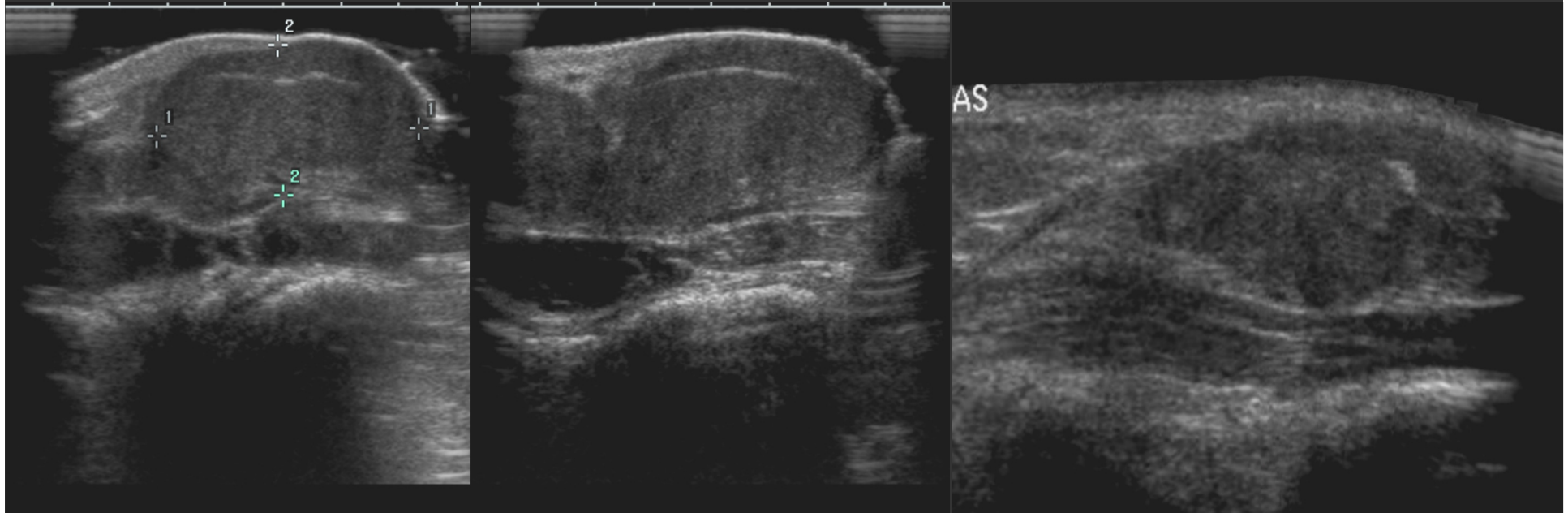

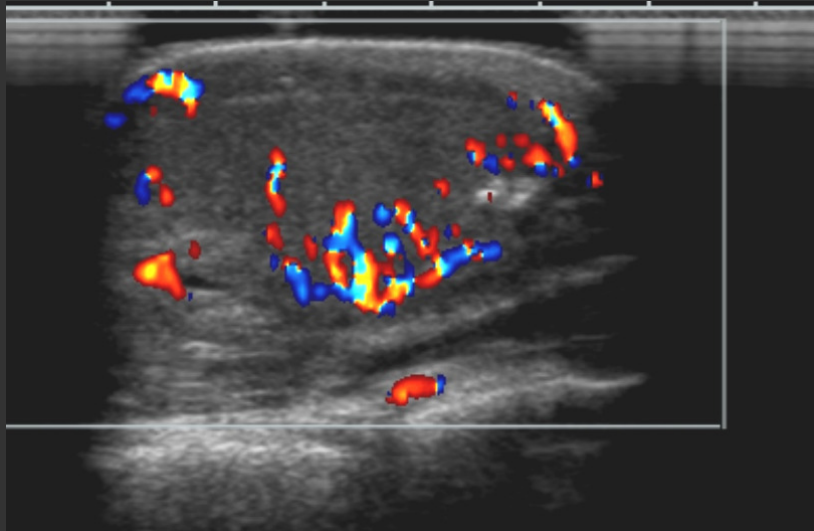

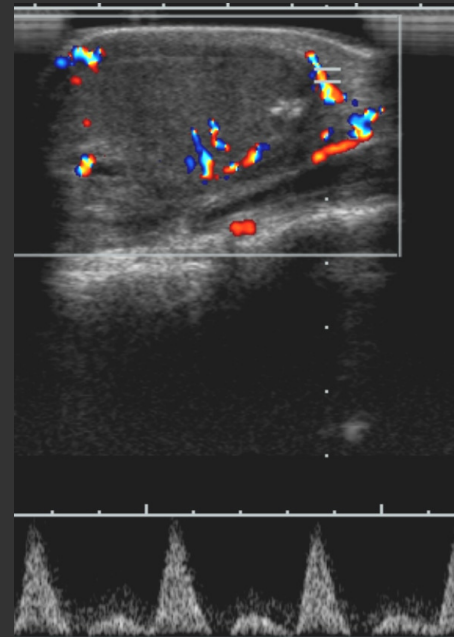

ECPR2011 Cases

Case 5

X-RAY



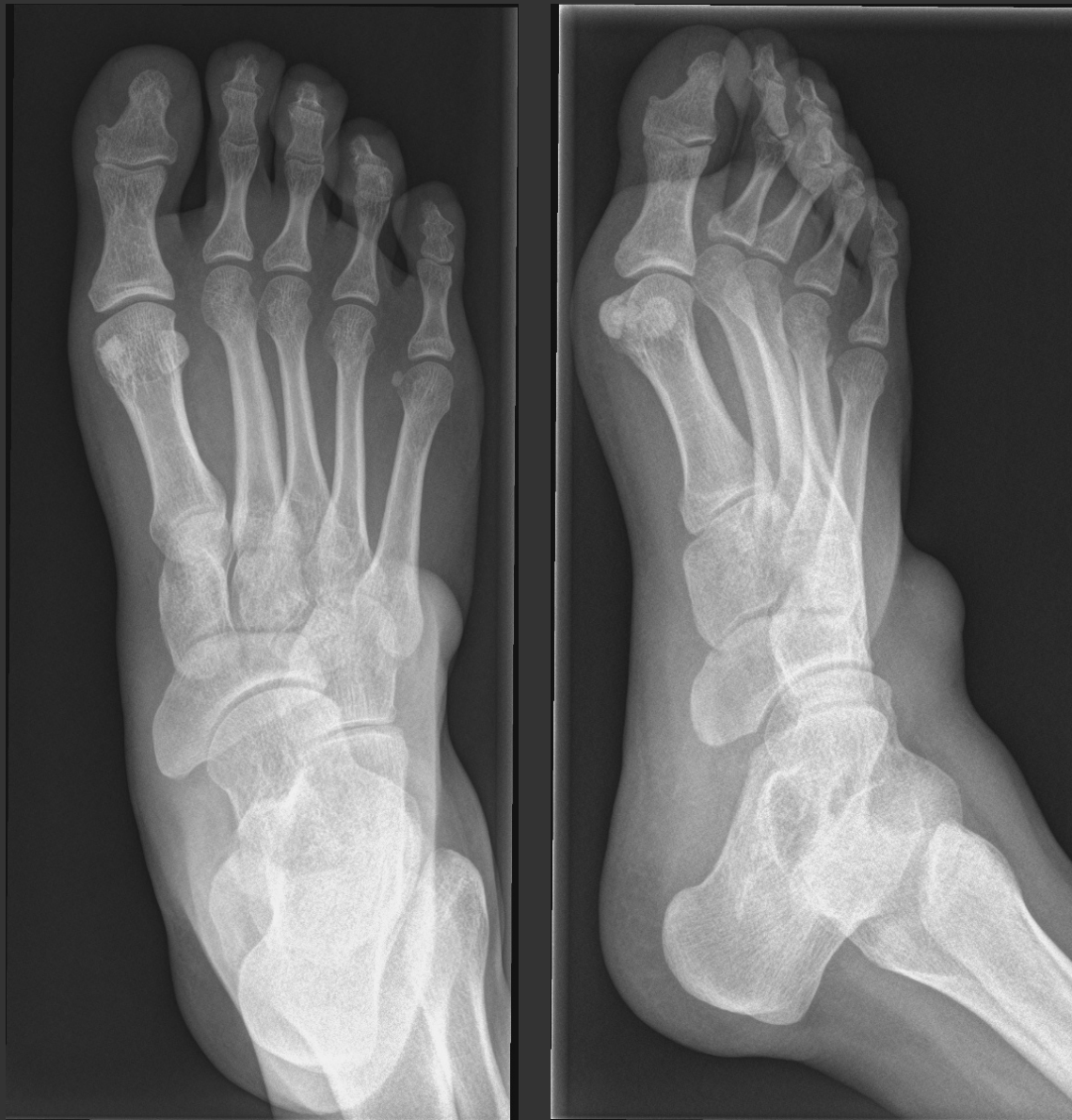

MRI



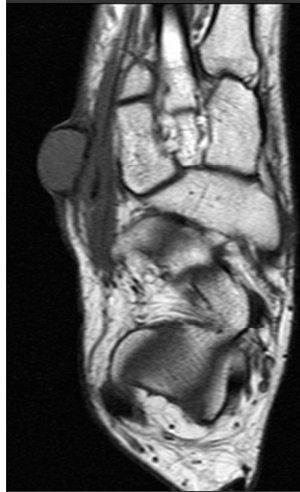

T1 WI



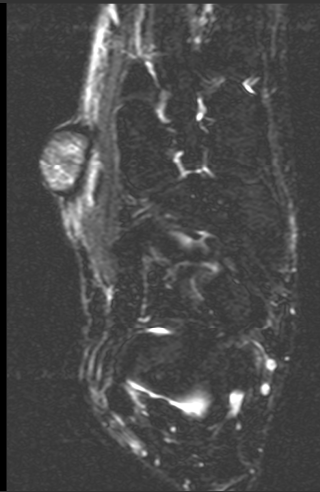

T2 FS WI



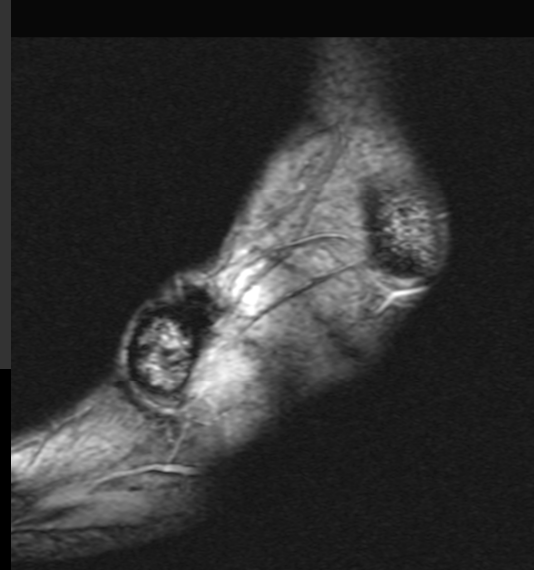

T2* WI

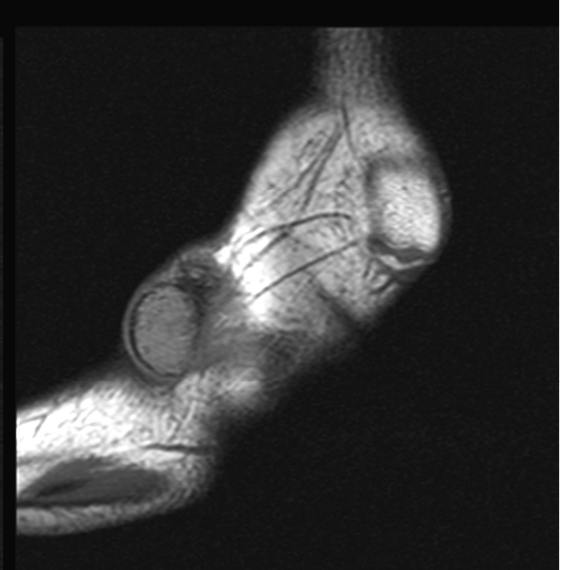

T1 WI



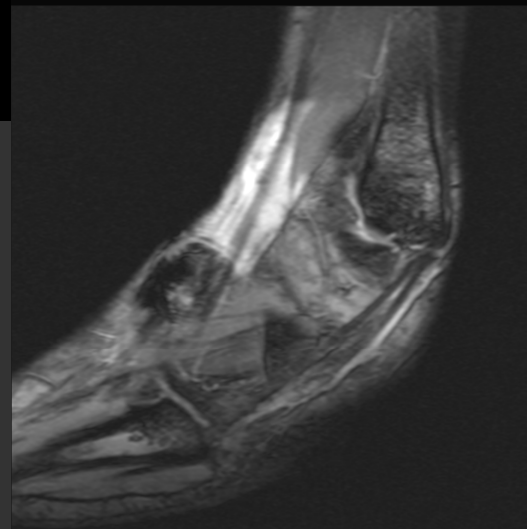

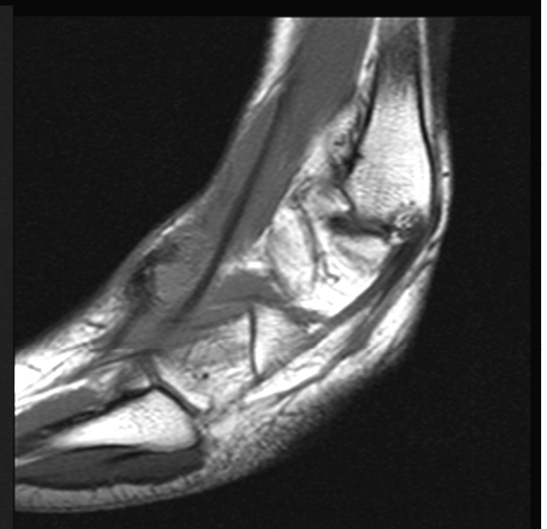

DINAMIC ENHANCEMENT





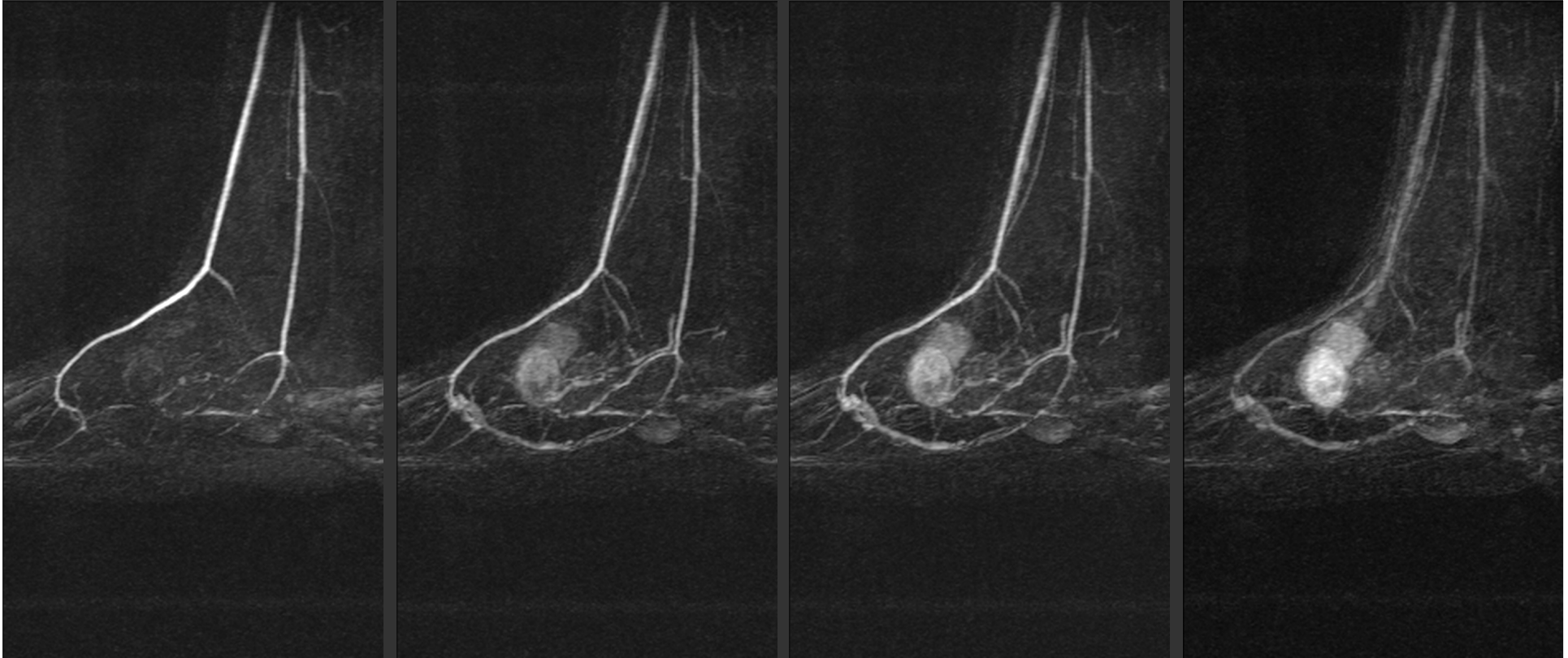

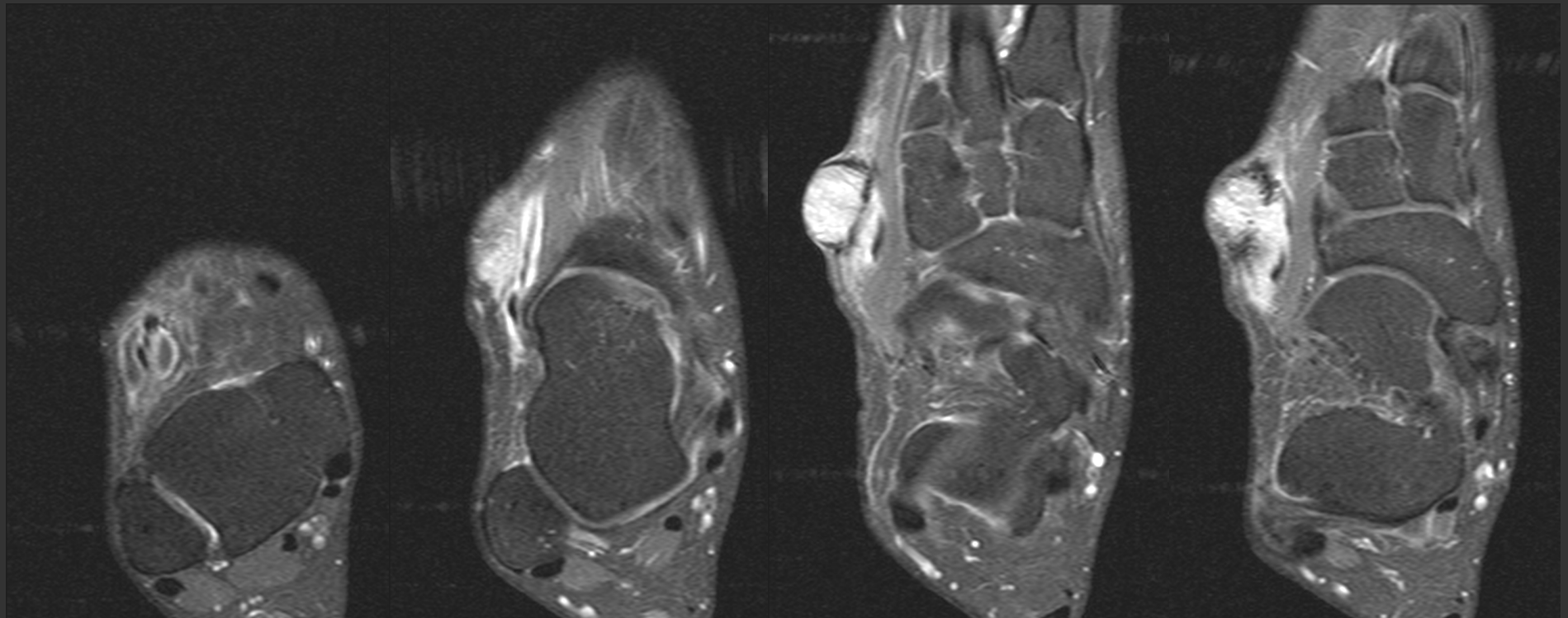

Axial T1FS WI Gad