

Case 3

- Male, 15 years old.
- CNS tumor on chemotherapy.
- Bone lesions detected on PET-CT.

CORONAL T2 WI



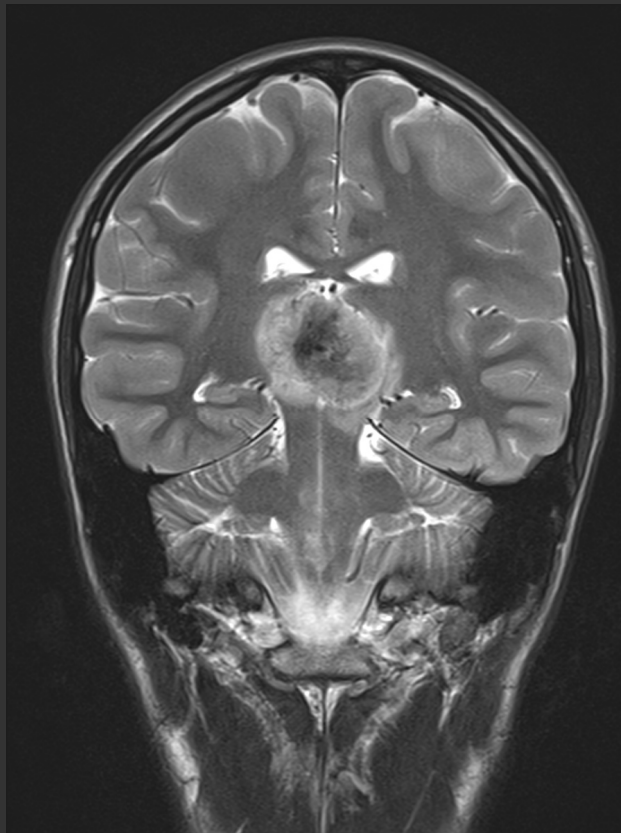

CORONAL T1 GAD WI



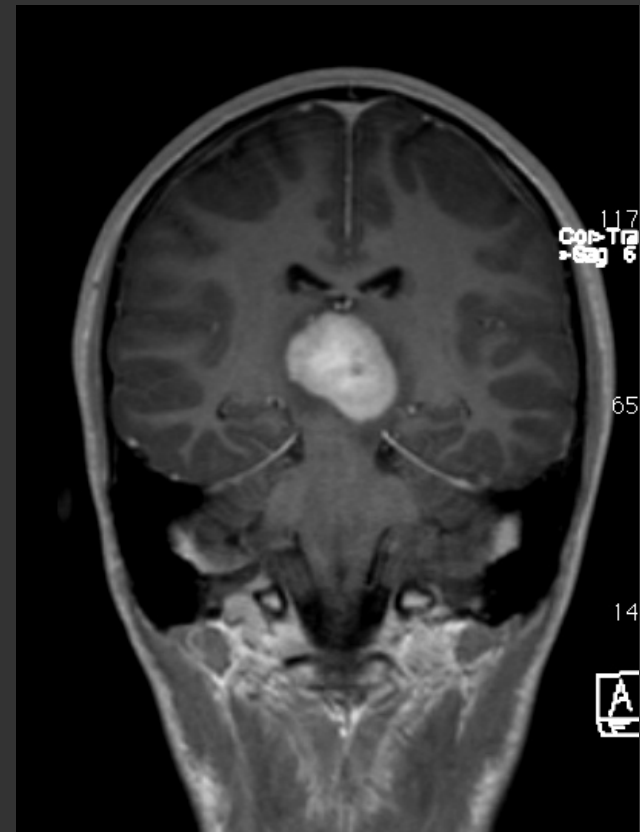

PET CT



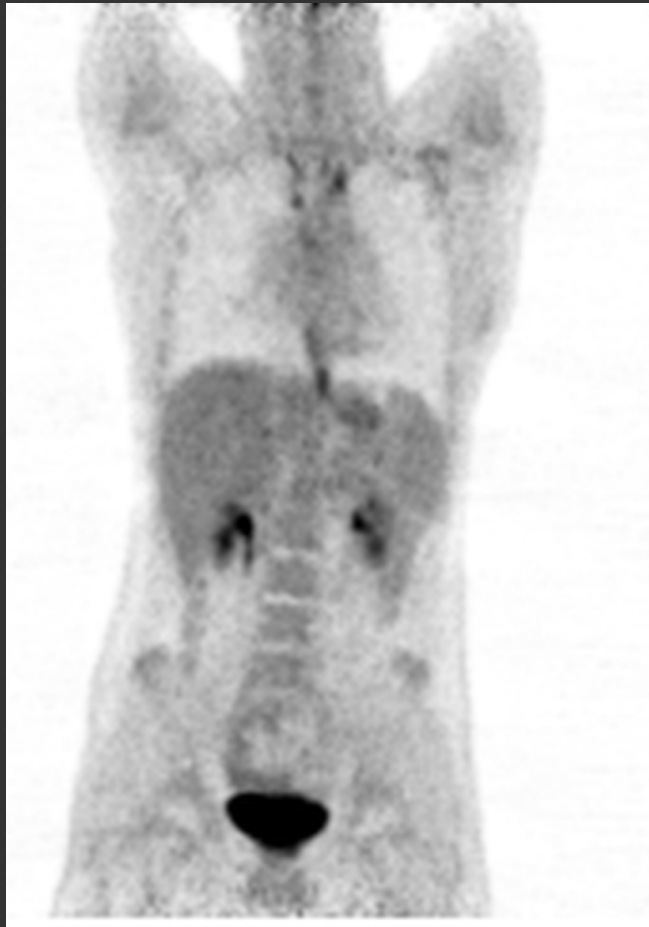

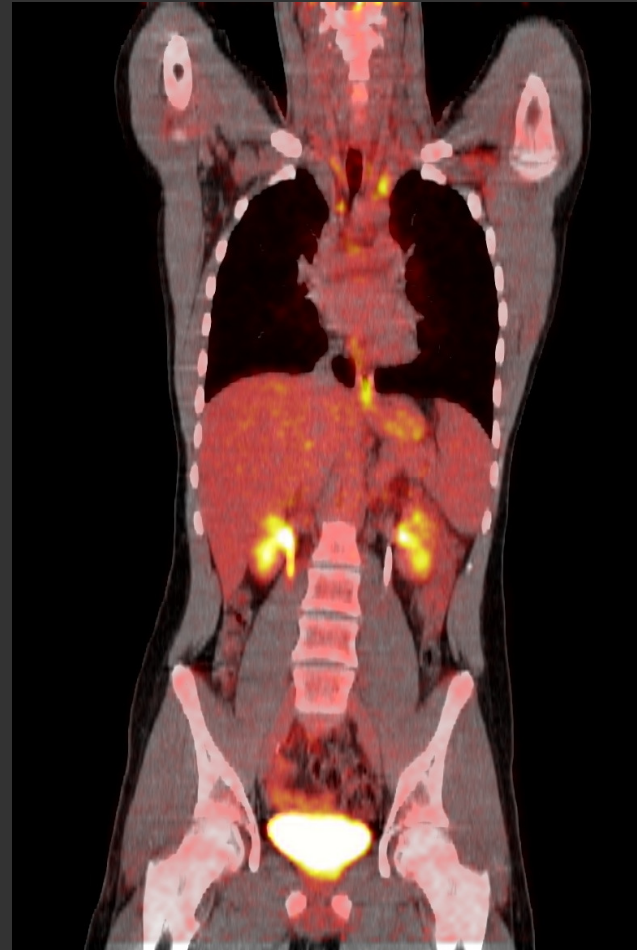

PET CT



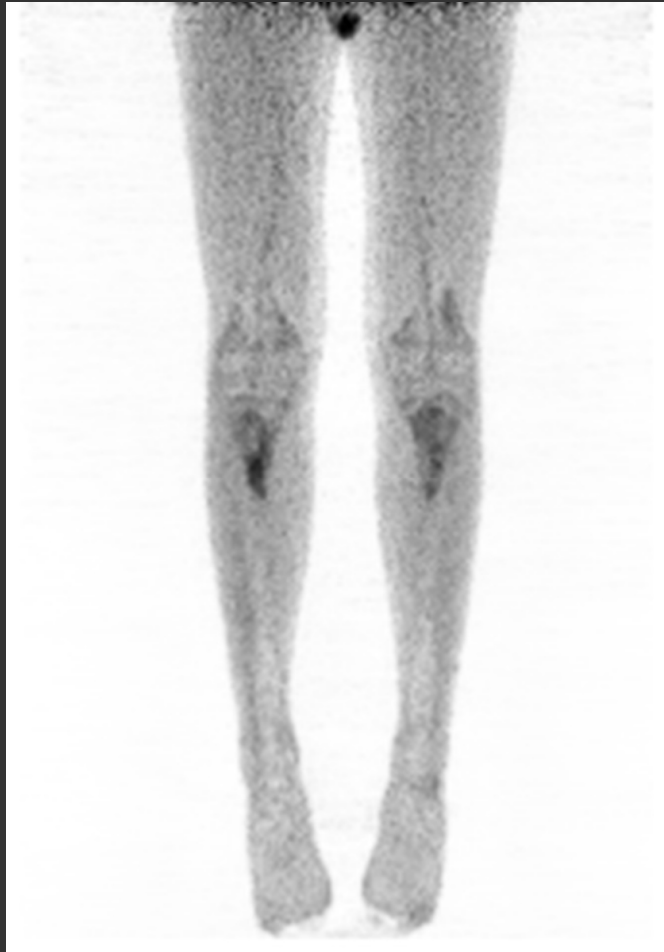

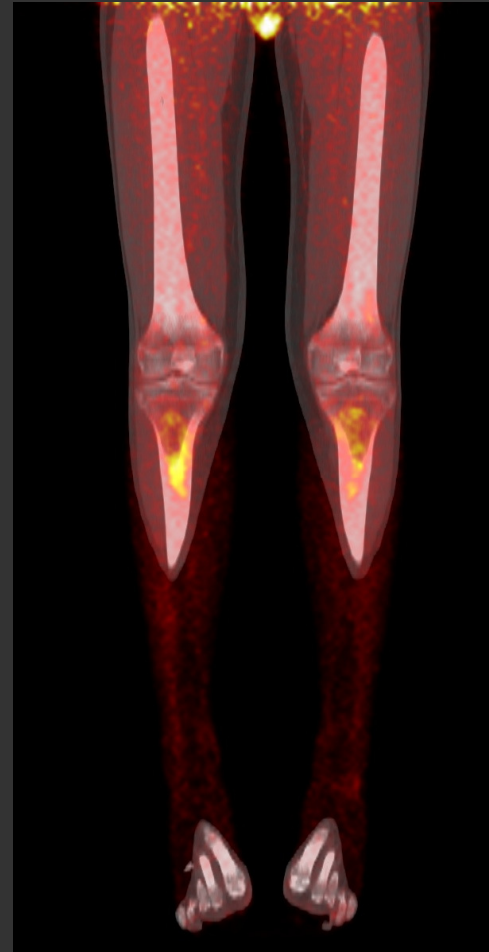

PET CT SUV 2.7







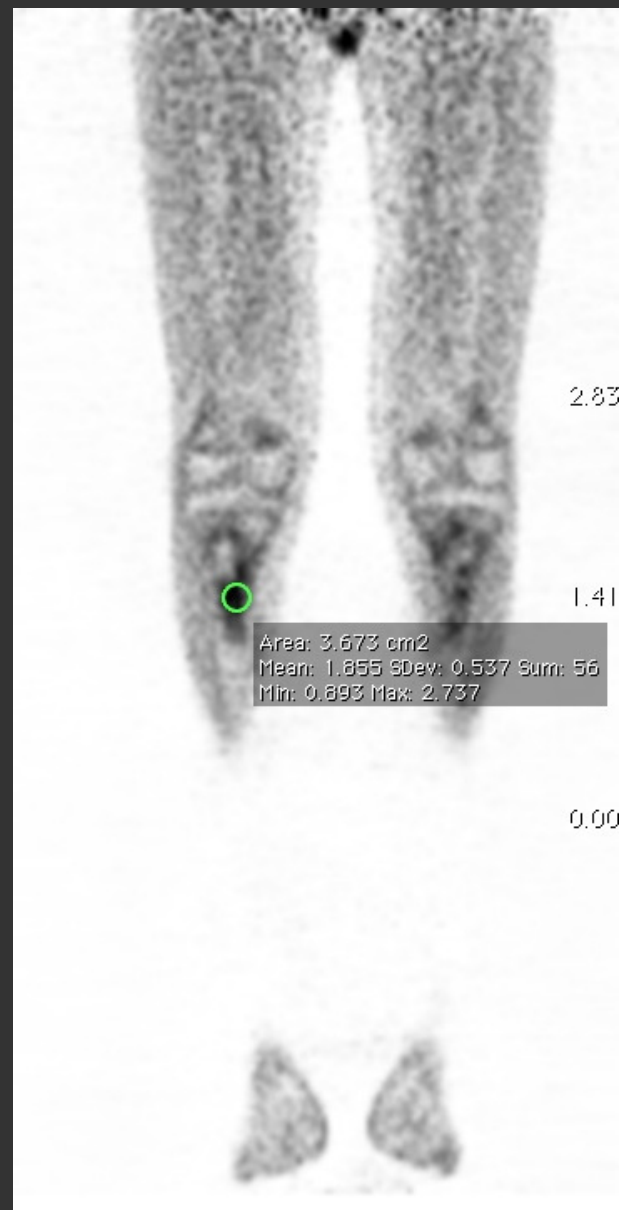

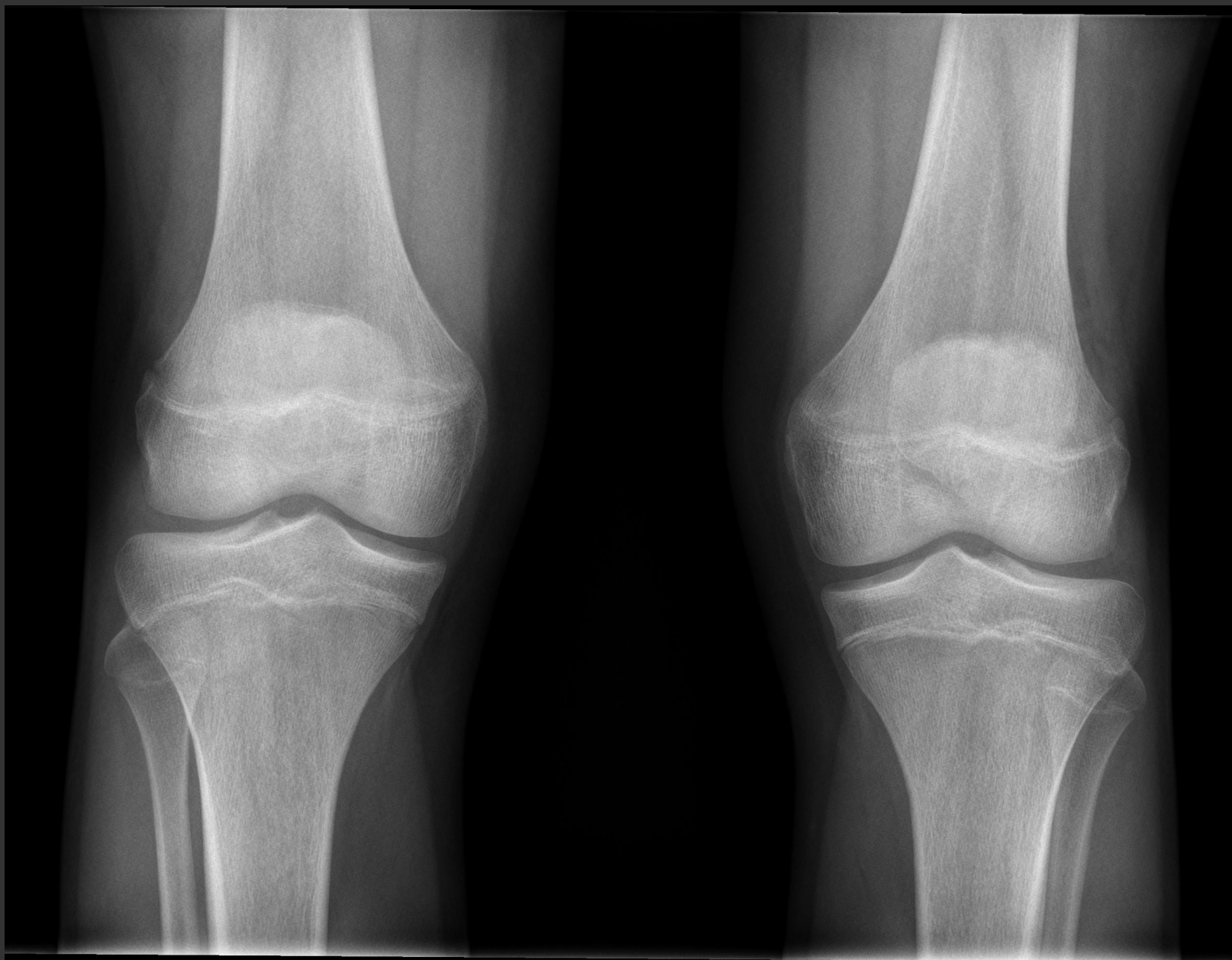

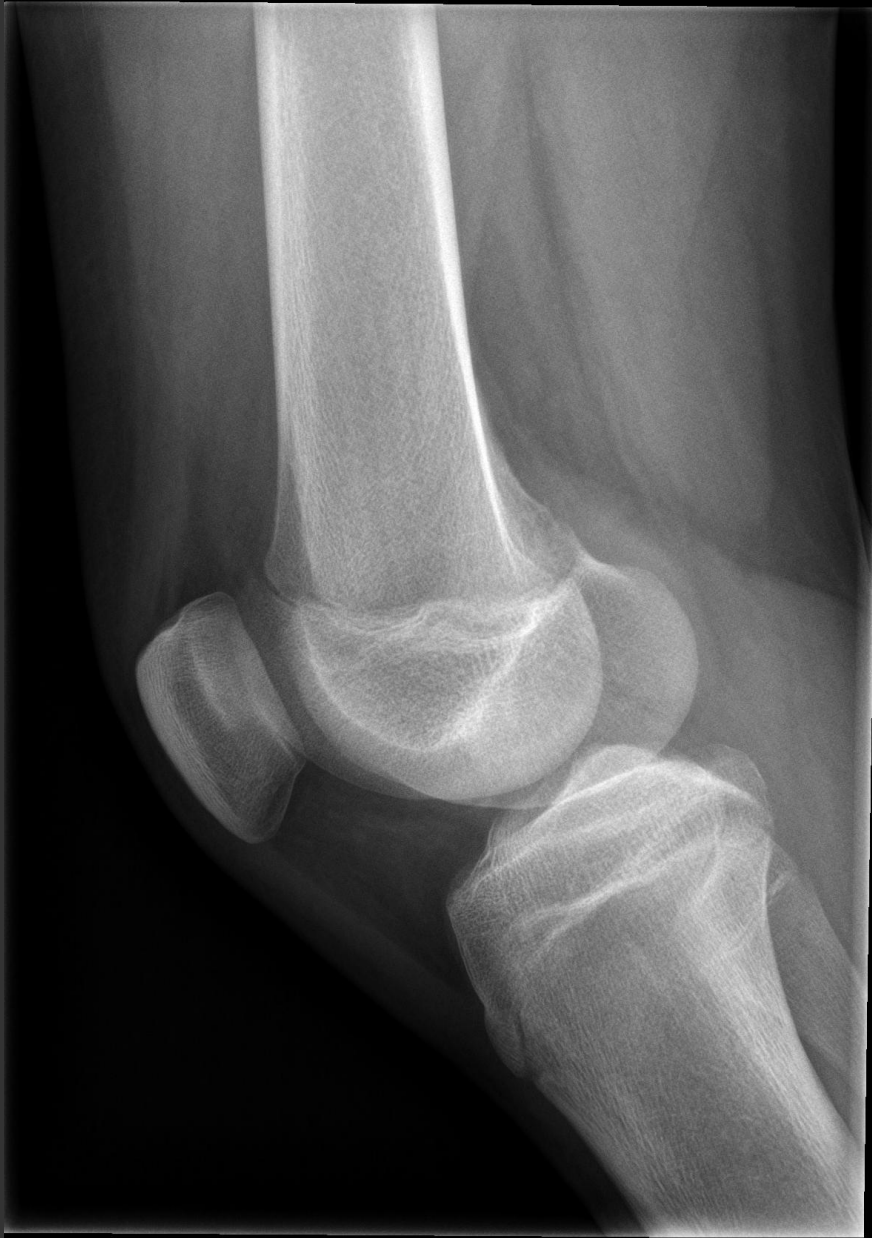

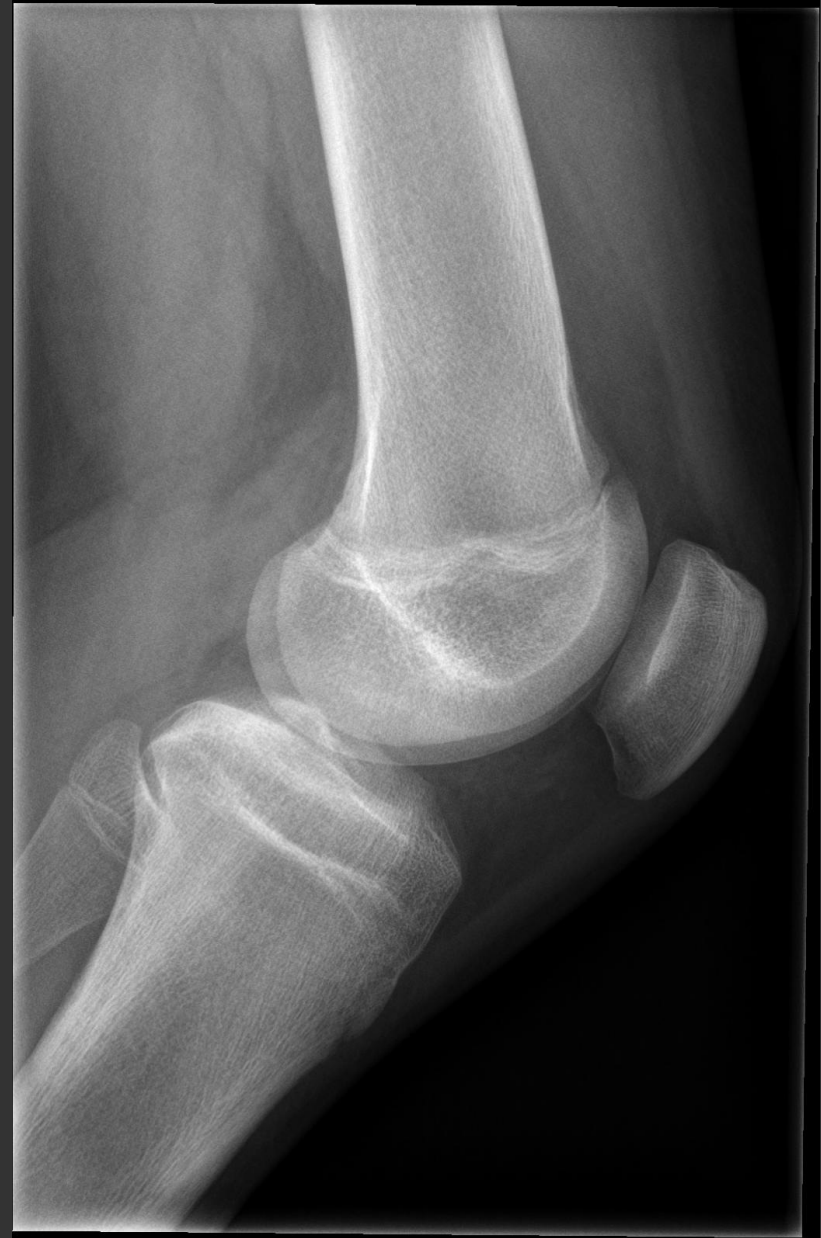

COR T1 WI



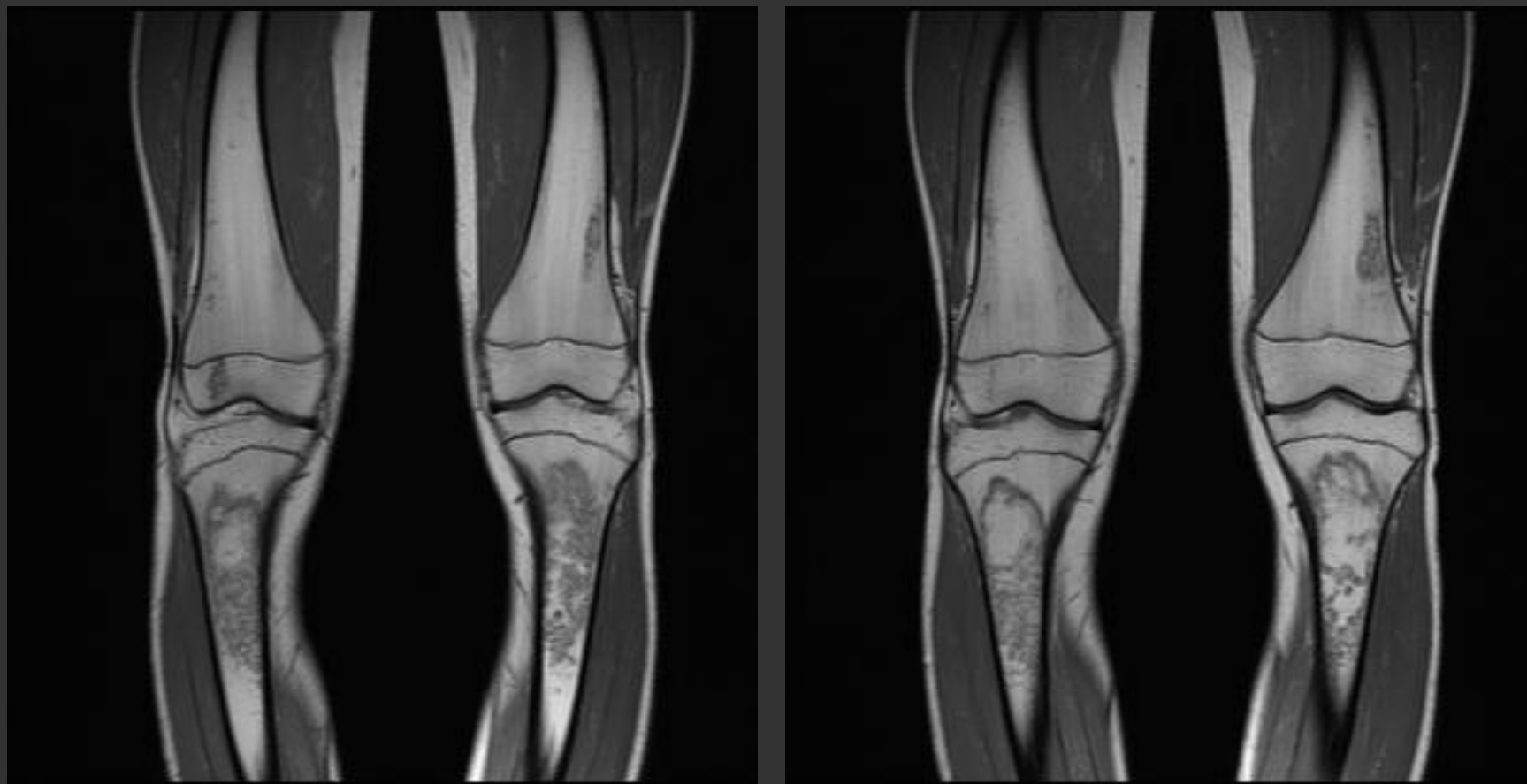

COR STIR

