## Case 1

15 years old.

 Pain and swelling of the wrist after FOOSH injury.

ECPR2011 Cases Case 1



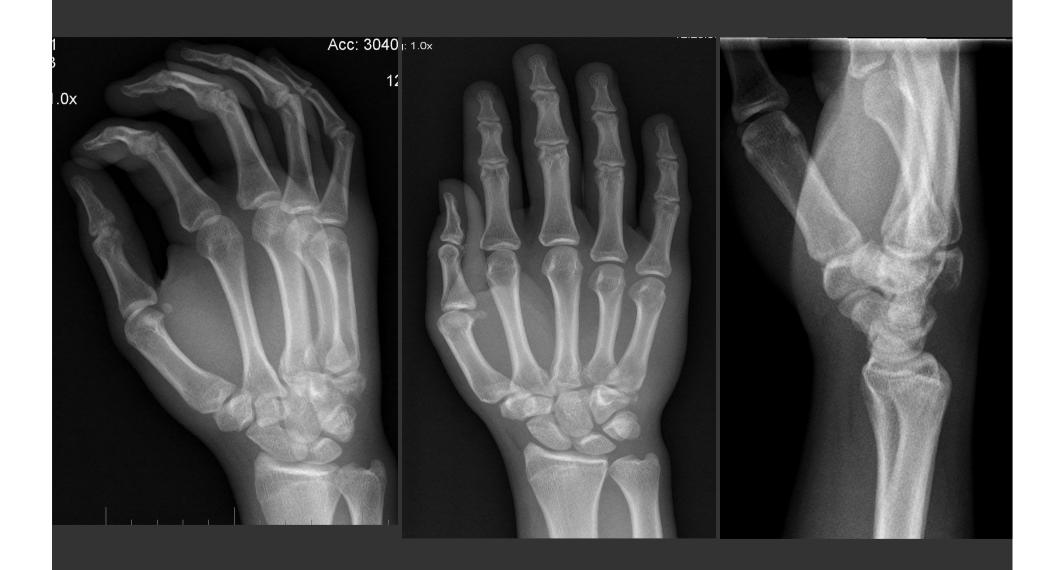

ECPR2011 Cases Case 1